

Werk

Titel: D. Jo. Frid. Blumenbachii Institutiones Physiologicae.

Autor: Blumenbach, Johann Friedrich

Verlag: Dieterich

Ort: Gottingae

Jahr: 1821

Kollektion: Blumenbachiana

Werk Id: PPN659038048

PURL: <http://resolver.sub.uni-goettingen.de/purl?PID=PPN659038048> | LOG_0053

OPAC: <http://opac.sub.uni-goettingen.de/DB=1/PPN?PPN=659038048>

Terms and Conditions

The Goettingen State and University Library provides access to digitized documents strictly for noncommercial educational, research and private purposes and makes no warranty with regard to their use for other purposes. Some of our collections are protected by copyright. Publication and/or broadcast in any form (including electronic) requires prior written permission from the Goettingen State- and University Library.

Each copy of any part of this document must contain there Terms and Conditions. With the usage of the library's online system to access or download a digitized document you accept the Terms and Conditions.

Reproductions of material on the web site may not be made for or donated to other repositories, nor may be further reproduced without written permission from the Goettingen State- and University Library.

For reproduction requests and permissions, please contact us. If citing materials, please give proper attribution of the source.

Contact

Niedersächsische Staats- und Universitätsbibliothek Göttingen
Georg-August-Universität Göttingen
Platz der Göttinger Sieben 1
37073 Göttingen
Germany
Email: gdz@sub.uni-goettingen.de

- m.* eiusdem lateris ventriculus.
- n.* arcus aortae.
- o.* truncus communis, abiens in
- p.* subclaviam dextram, et
- q.* eiusdem lateris carotidem.
- r.* sinistra carotis.
- s.* eiusdemque lateris subclavia.
- t.* arteria bronchialis communis (talis enim erat in eo funere) et intercostales ex aorta oriundae.
- u.* vena azygos.
- w.* vena coronaria sinistra, et
- x.* dextra.

TAB. II.

Fig. 1.

Oculus adulti hominis dexter, magnitudine auctiore, superiore corneae et scleroticae dimidio demto; resecto iridis limbo ab orbiculo ciliari, paululumque sublato, ut utraque oculi camera pateat.

v. p. 223 sq.

III





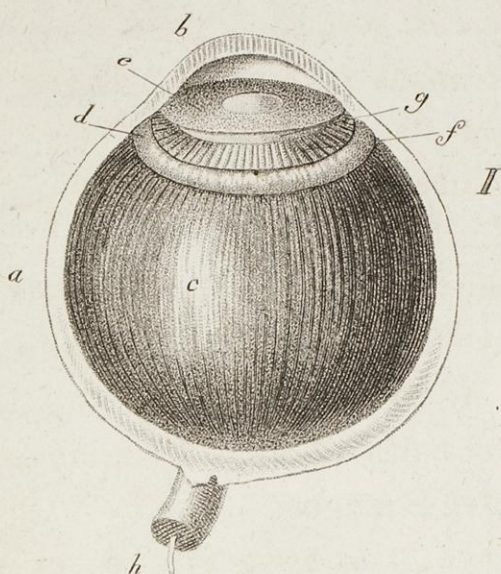

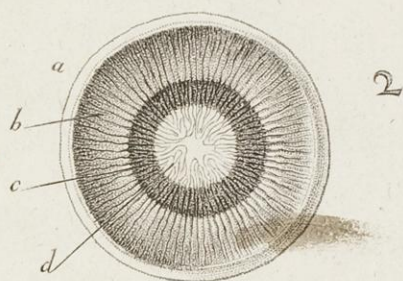

a.
b. c
c. c
d. c
e. in
f. c
g. c
h. n
t

An
conies

v.

a. scler
b. pro
c. urea
d. men
cent

- a.* sclerotica.
- b.* cornea.
- c.* chorioidea.
- d.* orbiculus ciliaris.
- e.* iris.
- f.* corpus ciliare.
- g.* capsula lentis.
- h.* nervus opticus cum arteria centrali.

Fig. 2.

Anterius segmentum oculi foetus octimestris itidem lente auctum.

v. pag. 228 sq.

- a.* sclerotica.
- b.* processus ciliares.
- c.* uvea.
- d.* membrana pupillaris, uti nunc iam centro fatiscere incipit.